NEUROANATOMÍA

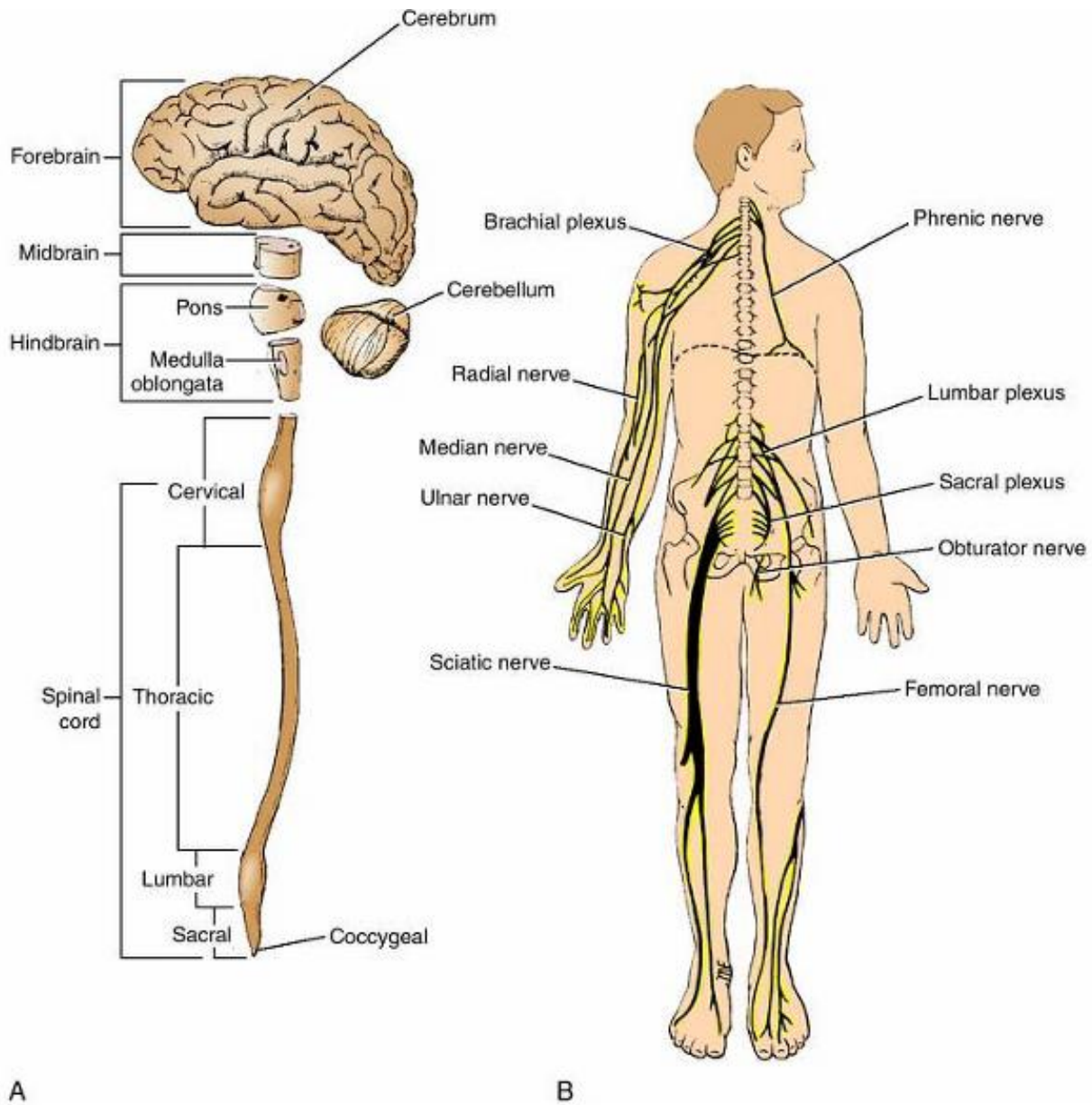

A

B

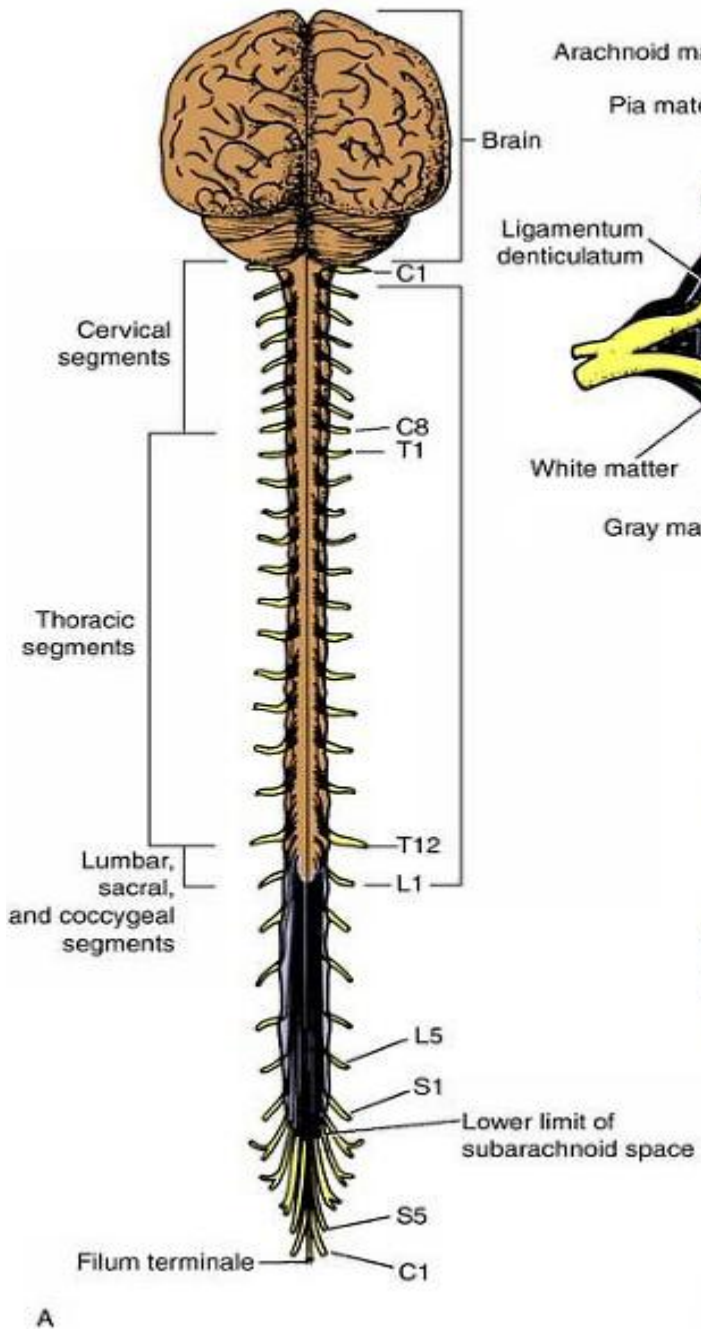

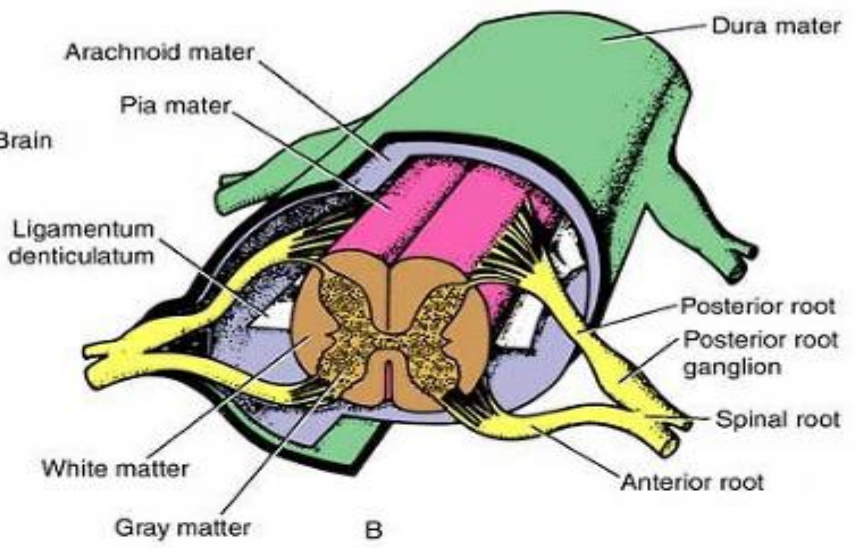

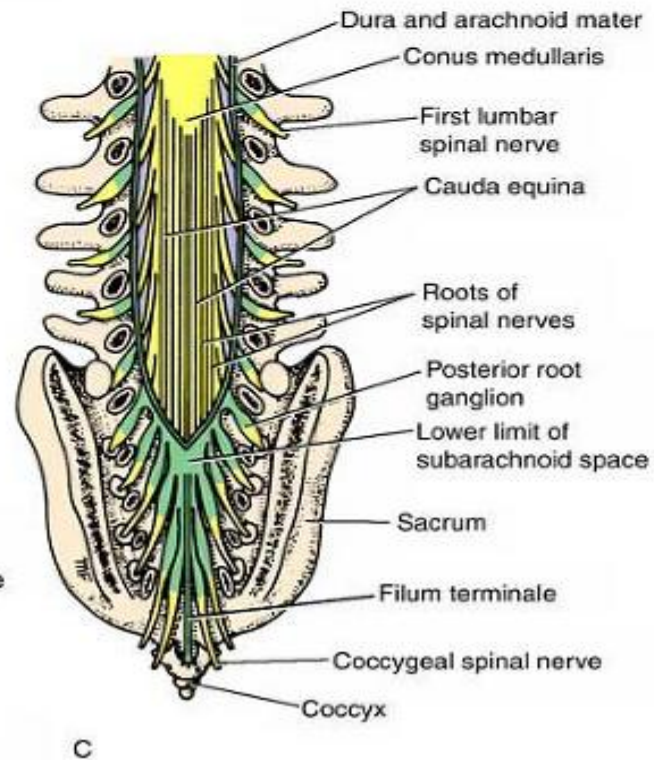

MÉDULA ESPINAL



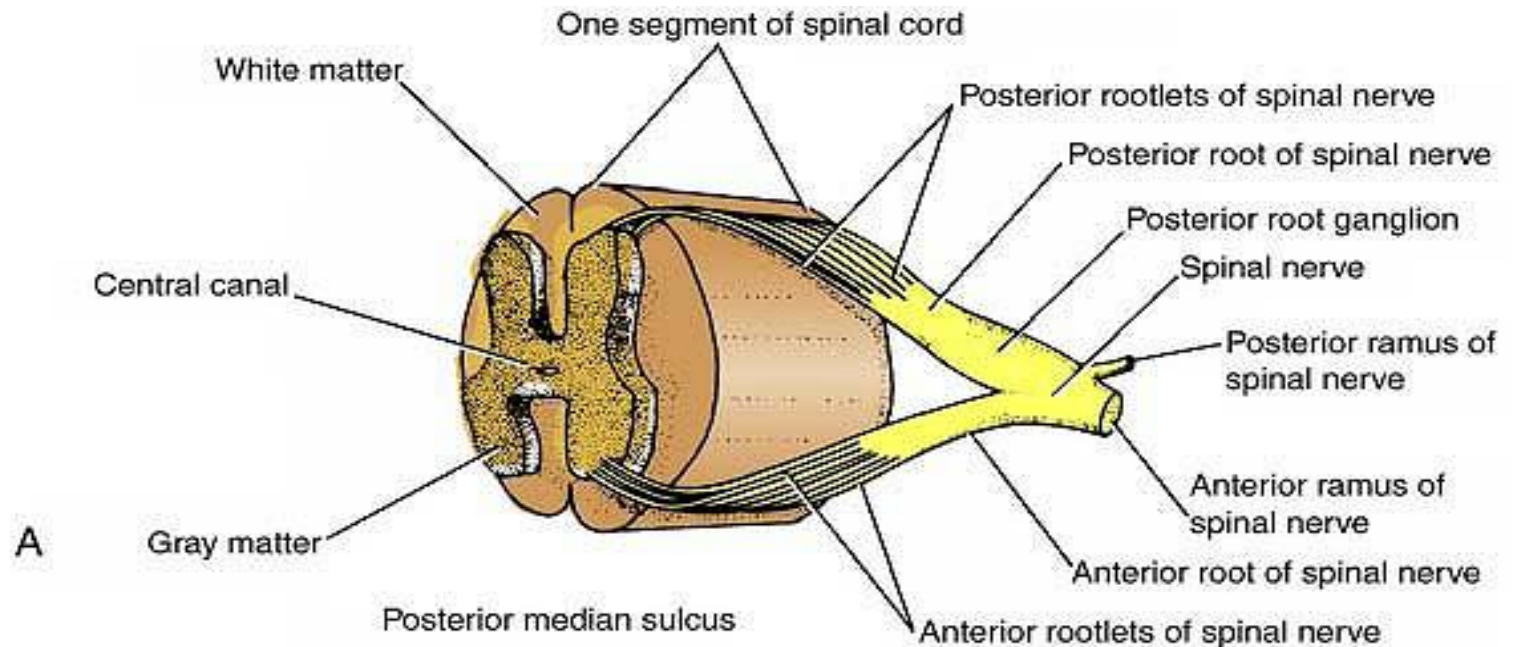

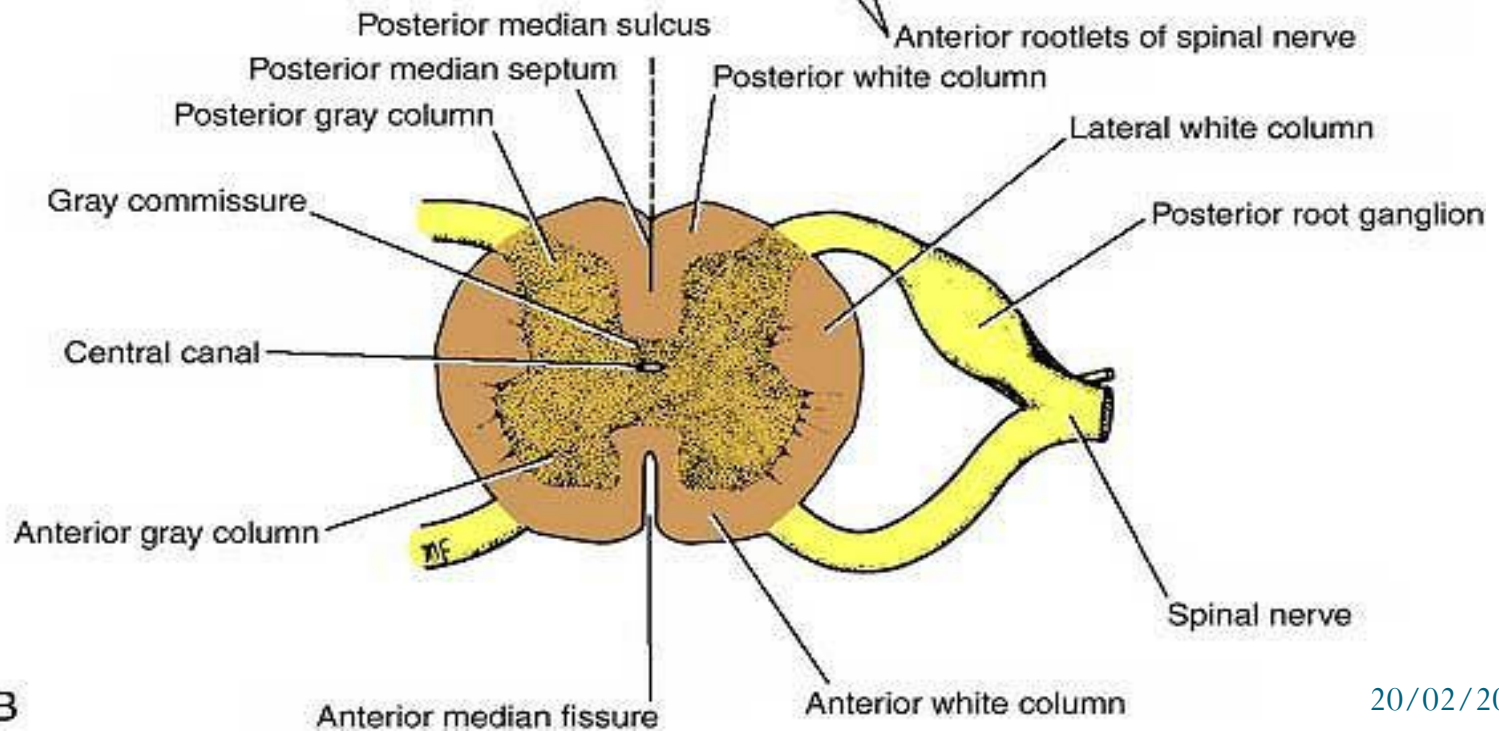

DERMATOMAS

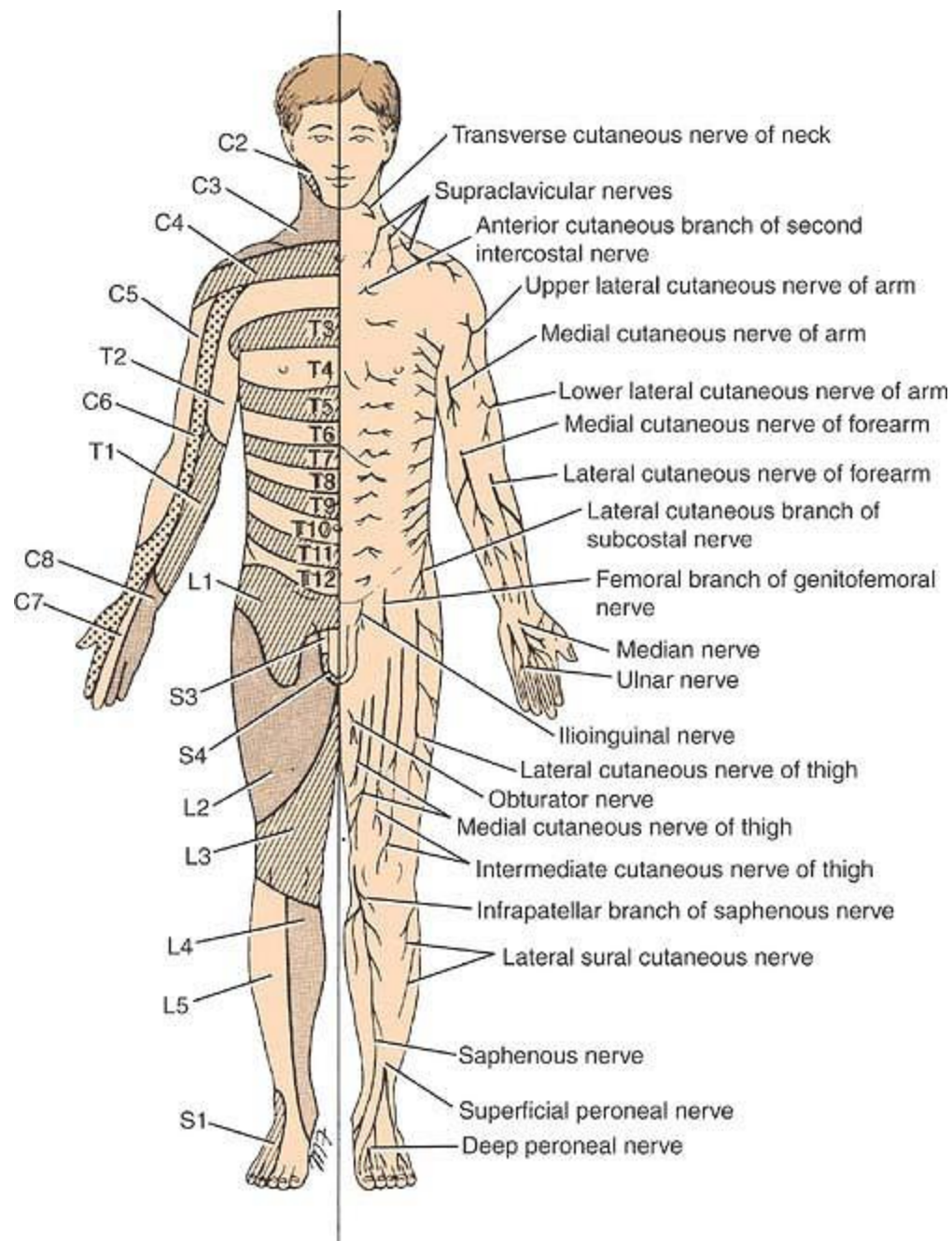

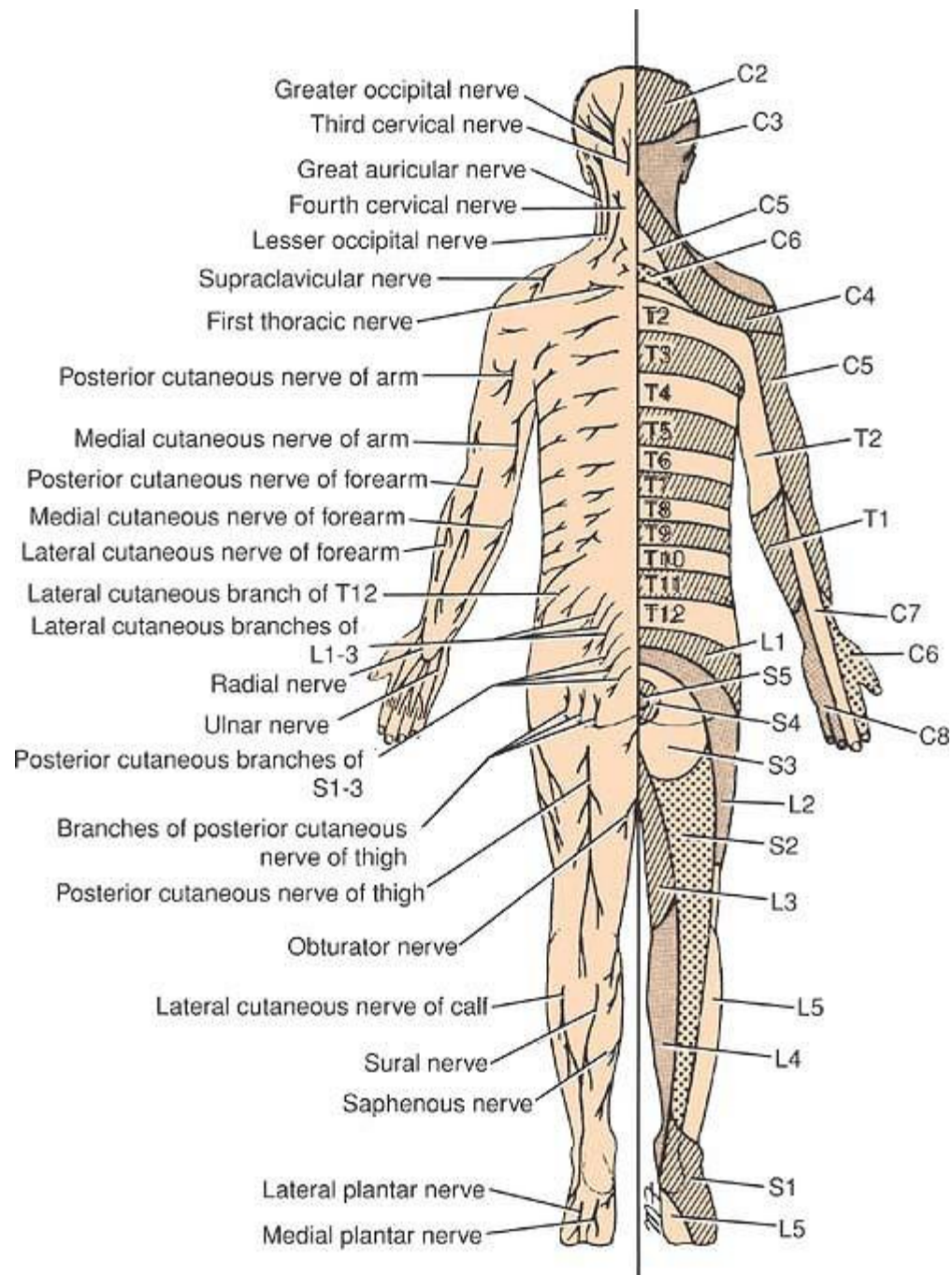

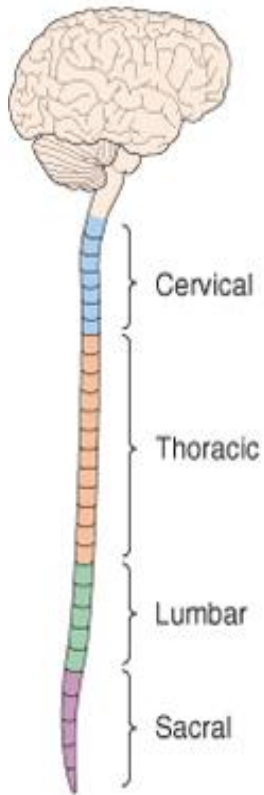

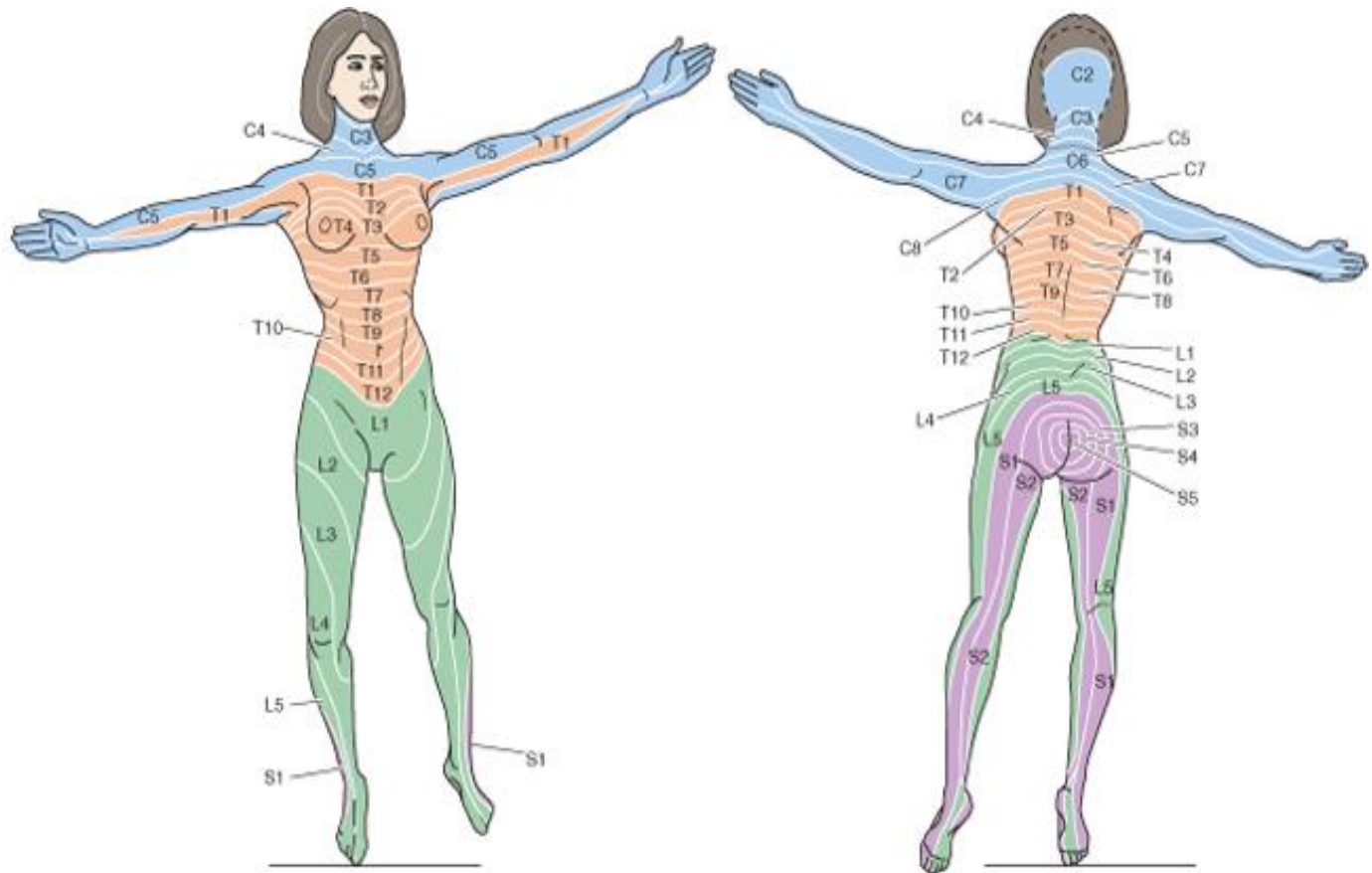

Boron & Boulpaep: Medical Physiology, 2nd Edition.
 Copyright © 2009 by Saunders, an imprint of Elsevier, Inc. All rights reserved.

VÍAS ASCENDENTES



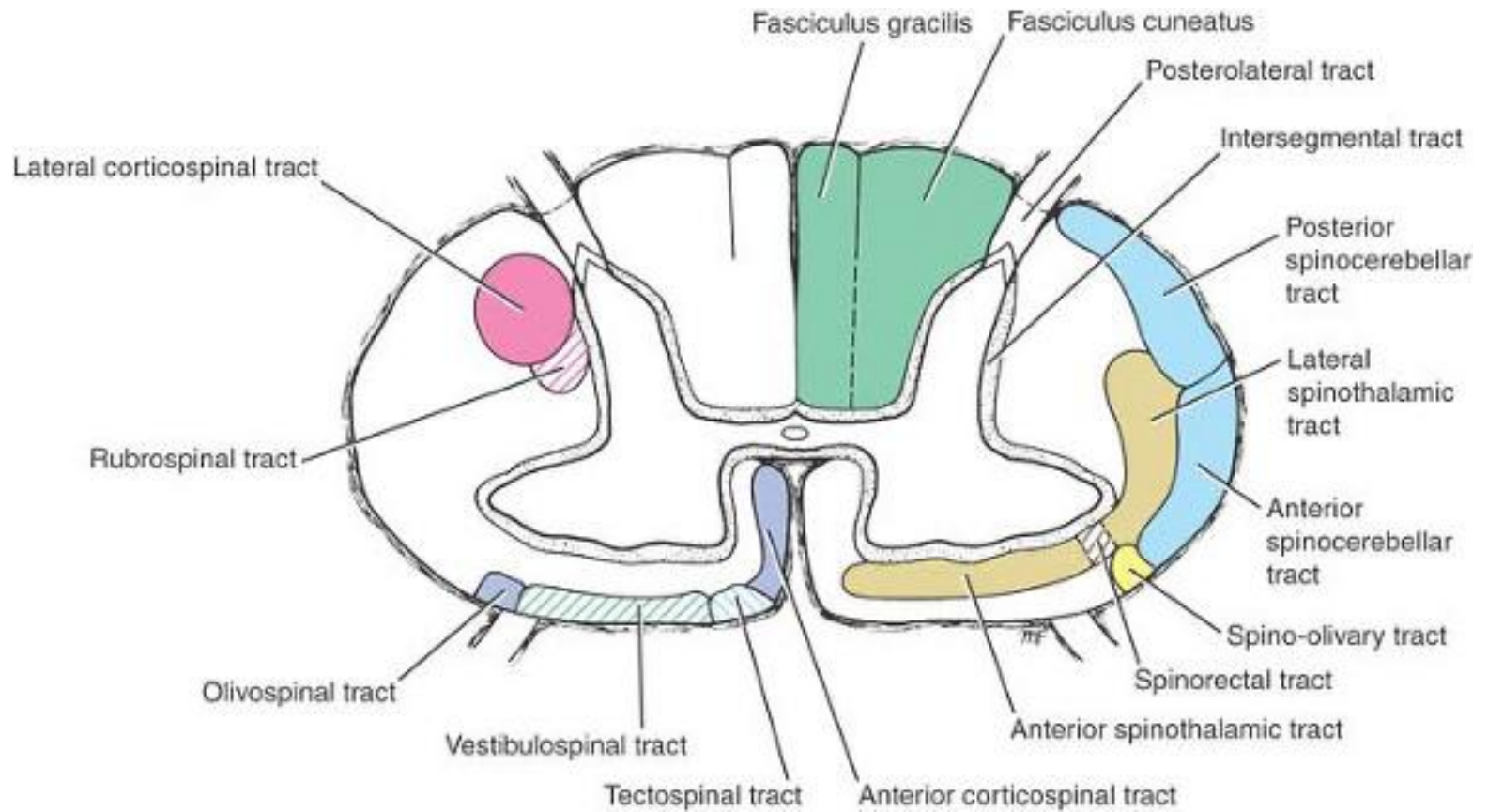

HACES ESPINOTALAMICOS ANTERIOR Y LATERAL



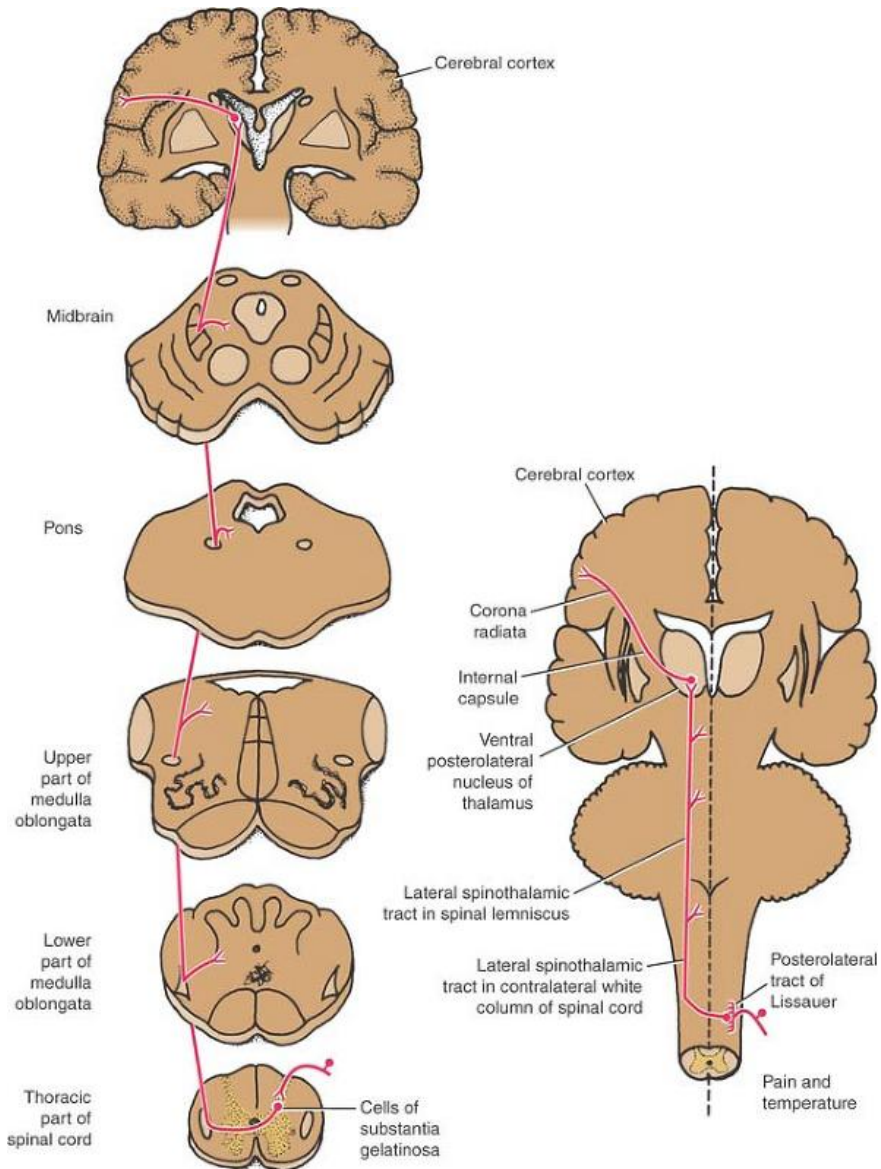

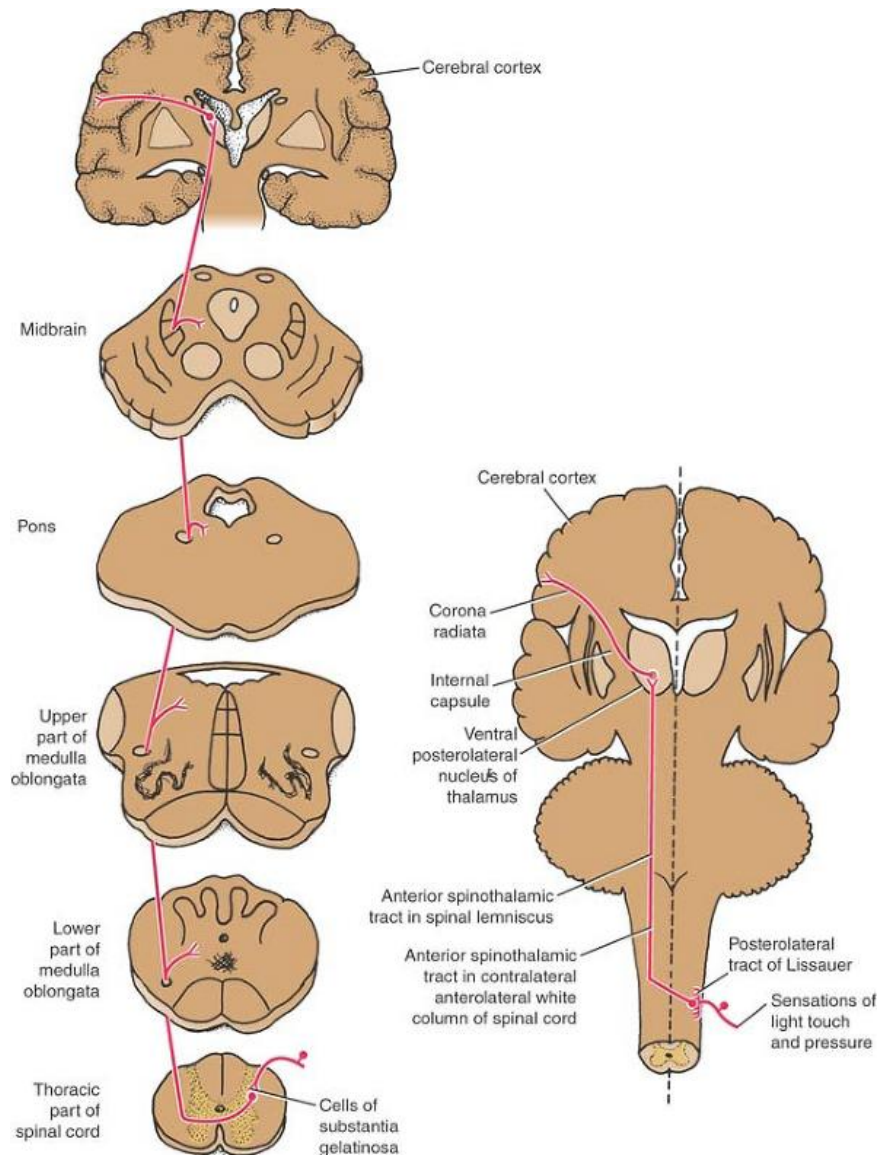

FASCÍCULOS GRÁCIL Y CUNEIFORME



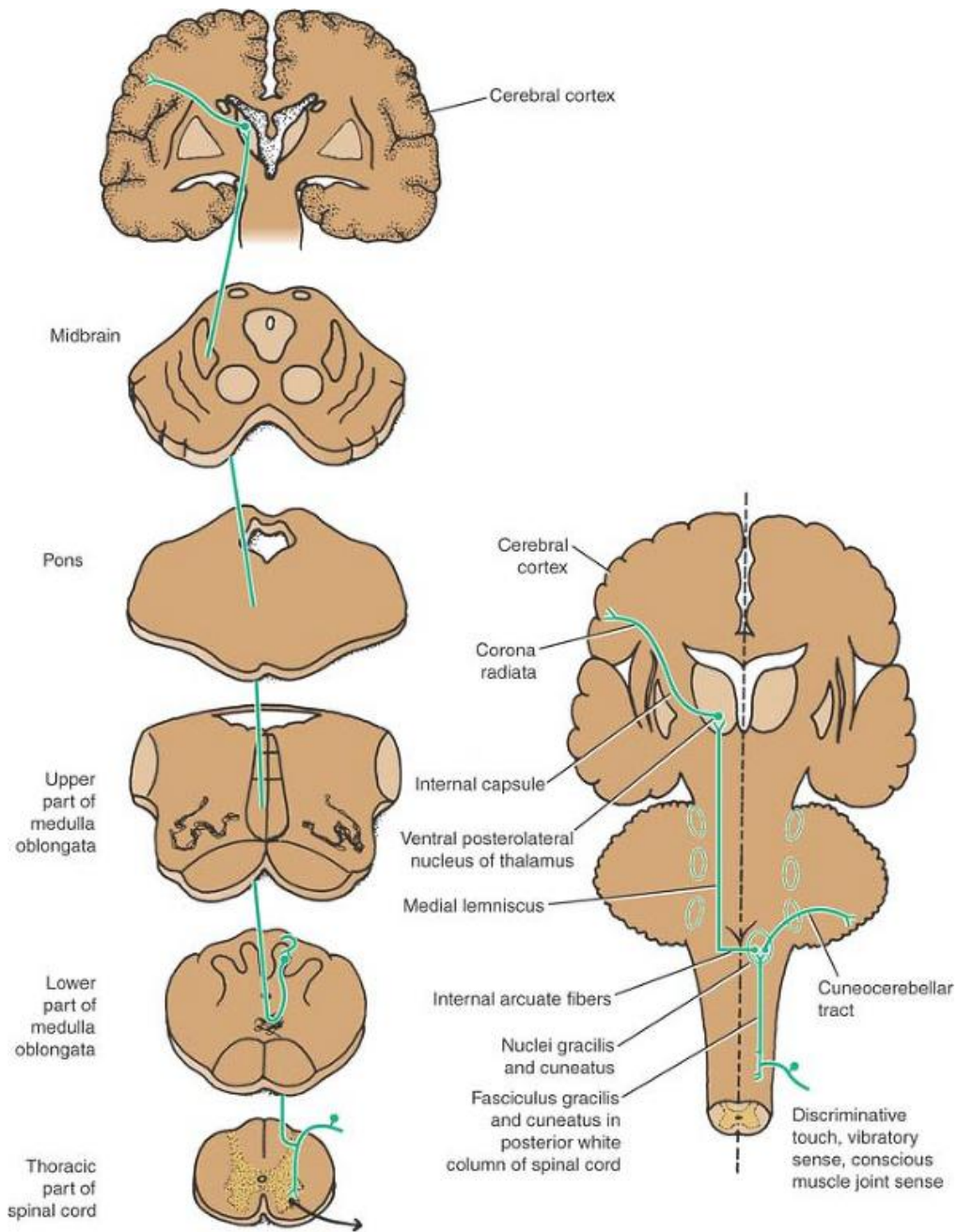

CORTEZA SOMATOSENSORIAL

